

Pharmacological treatment of idiopathic retroperitoneal fibrosis

Adrianna Niksińska  , Robert Kruszewski  , Witold Tłustochowicz 

Department of Internal Medicine and Rheumatology, Military Institute of Medicine – National Research Institute, Warsaw, Poland

Abstract

Idiopathic retroperitoneal fibrosis (IRF) is a rare disease characterized by inflammatory infiltration around the aorta, which can lead to clinical symptoms and complications, the most common of which is ureteral obstruction, potentially resulting in secondary renal failure.

A search of medical databases was conducted to compile a review article summarizing the immunosuppressive treatment options for IRF.

In addition to urological treatment, immunosuppressive drugs are used in the treatment of retroperitoneal fibrosis. The cornerstone of therapy remains glucocorticosteroids (GCs), whose effectiveness and relatively rapid effect have been proven. However, the issue of frequent disease relapses after discontinuation of GCs still remains, prompting clinicians to investigate the effectiveness of other immunosuppressive agents.

The efficacy of numerous immunosuppressive and biological medications in the treatment of IRF has been demonstrated in several studies; however, studies involving larger patient groups are still needed.

Key words: treatment, immunosuppressive, idiopathic, retroperitoneal fibrosis.

Introduction

Retroperitoneal fibrosis (RPF) is a rare chronic disorder characterized by formation of a fibroinflammatory mass in the retroperitoneal space. The most common type of RPF is idiopathic, while the remaining cases, referred to as secondary RPF, are associated with malignancies, infections, radiotherapy, drugs and prior surgery [1–5]. Idiopathic retroperitoneal fibrosis (IRF), along with inflammatory abdominal aortic aneurysms and perianeurysmal fibrosis, is part of a broader spectrum of disorders known as chronic periaortitis (CP) [1]. The fibrous tissue typically forms around the abdominal aorta and iliac arteries but can also affect other retroperitoneal structures, such as ureters, kidneys and inferior vena cava, which can lead to severe complications including ureteral obstruction (observed in 60–70% of cases), hydronephrosis, impaired kidney function and deep vein thrombosis [2, 3]. The most frequent clinical signs of RPF involve abdominal and/or lower back pain, though other less commonly observed symptoms include weight loss, fatigue, nausea, anorexia, and others [3, 4]. Retroperitoneal fibrosis may also be a manifestation of immuno-

globulin G4-related disease (IgG4-RD), which may affect other organs, most commonly the pancreas, bile ducts, and lacrimal and salivary glands. In cases of IgG4-RD, histopathological examination is necessary to confirm the diagnosis [6]. According to the literature, 30–60% of RPF cases are caused by IgG4-RD. No significant differences in treatment efficacy have been observed between patients with IRF and those with IgG4-RD; however, elevated serum IgG4 concentrations may be associated with a less favorable therapeutic response and an increased risk of relapse [7, 8]. The RPF diagnosis is based on clinical evaluation, laboratory tests, imaging and, if needed, a biopsy. It is crucial to exclude malignancies, infections, and other secondary causes of RPF [1, 5]. Laboratory studies frequently reveal increased acute-phase reactants (APR), anemia, and an elevated creatinine serum level secondary to ureteral compression. Increased concentration of C-reactive protein (CRP) and erythrocyte sedimentation rate (ESR) are present in approximately 80% of patients and are used to monitor disease activity [1, 3, 4]. Contrast-enhanced computed tomography (CT) is considered as the gold standard in both diagnosis and treatment monitoring, as it provides

Address for correspondence

Adrianna Niksińska, Department of Internal Medicine and Rheumatology, Military Institute of Medicine – National Research Institute, 128 Szaserów St., 04-141 Warsaw, Poland, e-mail: ada.niksinska@gmail.com

Submitted: 29.05.2025; **Accepted:** 30.09.2025; **Published online:** 10.06.2026

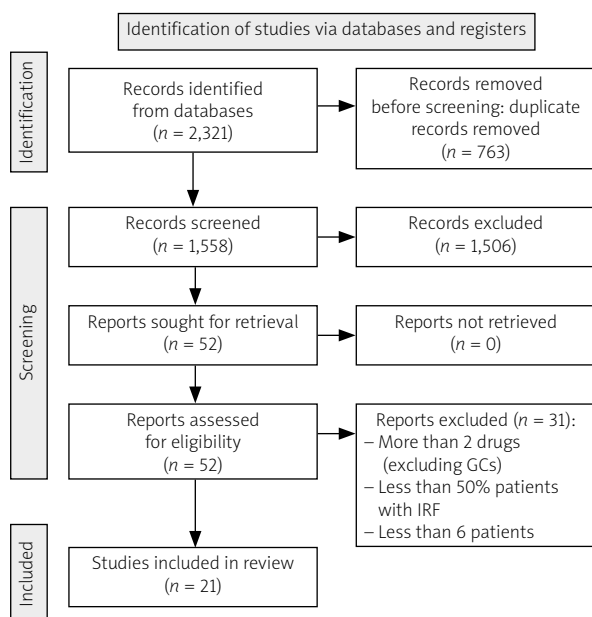

Figure 1. PRISMA flow diagram illustrating literature search and study selection.

IRF – idiopathic retroperitoneal fibrosis, GCs – glucocorticosteroids.

detailed imaging of the periaortic soft tissue mass and the involvement of other retroperitoneal structures [2, 5]. Gadolinium magnetic resonance imaging (MRI) is an alternative in cases in which CT is contraindicated. Although it illustrates a more detailed contrast between soft tissues, and diffusion-weighted imaging can be helpful to distinguish chronic RPF from neoplasms, it does not differentiate between active and chronic RPF [9]. ¹⁸F-fluorodeoxyglucose positron emission tomography (FDG-PET) is useful to assess the metabolic activity of retroperitoneal masses at the introduction of treatment and during follow-up [2, 5]. Biopsy is considered an effective method for confirming diagnosis in cases of atypical radiological presentation of RPF or when malignancy is suspected. In the absence of diagnostic uncertainty, biopsy can be omitted, particularly considering the invasive nature of the procedure [5, 10–13].

The treatment options include pharmacotherapy and urological management. The most common and highly effective drugs used to treat IRF are glucocorticosteroids (GCs), although there is a high risk of recurrence of the disease after treatment discontinuation [10–12]. Use of other immunosuppressive agents as disease-modifying therapy is increasingly common and reduces the dose and duration of treatment with GCs [14–21]. When ureteral obstruction with impaired kidney function occurs, urological procedures may be necessary. Ureteral stenting is the most frequently performed procedure, with nephrostomy being another conservative

option. Ultimately, severe and refractory cases may require ureterolysis [5].

Since there are no recommendations for treating IRF, a summary of available pharmacological therapeutic choices is necessary.

Material and methods

A search of medical databases including PubMed and Scopus was performed for articles published between January 2000 and February 2025 using the following keywords: retroperitoneal fibrosis, idiopathic, immunosuppressive, treatment, GC, tamoxifen (TMX), mycophenolate mofetil (MMF), azathioprine (AZA), methotrexate (MTX), cyclophosphamide (CYC), and rituximab (RTX). The initial search was conducted in October 2024 and the final one in March 2025.

The inclusion criteria were studies written and published in English focusing on the treatment of IRF (more than 50% of patients with IRF), discussing treatment of at least 6 patients using no more than 2 different medications, excluding GCs. Due to the rarity of the disease, most studies included small patient cohorts. Therefore, only studies involving more than 6 patients and using no more than 2 additional drugs besides GCs were included in the analysis. This approach allowed for a comparison of treatment efficacy beyond individual case reports, thereby increasing the credibility of treatment effectiveness.

Articles describing treatment of more than 50% of patients with IgG4-related RPF or CP were not included. The PRISMA plot is presented in Figure 1. Twenty-one studies met the criteria for this narrative review.

Importantly, most of the authors define successful treatment and recurrence of the disease differently. Outcomes such as a reduction in clinical symptoms and periaortic fibrous mass, as well as a decrease of inflammatory marker levels and removal of ureteral stents or nephrostomy in various combinations, were perceived as a satisfactory response to therapy. This is presented in the tables below. Table I summarizes studies on the treatment of IRF with GCs and TMX. Table II provides a summary of studies on immunosuppressive therapy, used in combination with GCs, while Table III presents the treatment of IRF with biological agents, in some cases combined with GCs.

At the same time, a search for review articles was conducted. Steimer et al. [22] published a meta-analysis on the subject, but the literature search only included studies published up to 2021, and therefore treatment with MTX, tocilizumab (TCZ), and sirolimus (SRL) was not discussed. Carey et al. [23] focused on RPF patients with obstructive uropathy and did not compare medical therapeutic methods directly.

Table I. Studies evaluating glucocorticoids and tamoxifen for idiopathic retroperitoneal fibrosis

Author	Type of study	n	Treatment	Initial dose of GCs	Stents*	Mass regression	Treatment success**	Relapse
Fry et al. 2008 [10]	Retro	24	Prednisolone	30 mg	18/20 patients	ND	C+A	6/24
Van Bommel et al. 2007 [11]	Retro	24	Prednisone	60 mg	3/5 patients	19/24	18/24 C+A+M+U	13/18
Morin et al. 2019 [12]	Retro	23	Prednisone	1 mg/kg	ND	ND	21/23 C+A+M/S	6/23
Azizi et al. 2020 [13]	Retro	12	Steroids	0.5–1 mg/kg	ND	ND	9/12 C+A+M/S	0/12
Van Bommel et al. 2012 [24]	Pros	55	TMX 40 mg	None	ND	47/55	36/55 C+M+U	ND
Brandt et al. 2014 [25]	Retro	31	TMX 40 mg	None	17/29 patients	22/31	ND	0/31
Vaglio et al. 2011 [26]	RCT	18	Prednisone	0.5 mg/kg	ND	ND	ND	3/18
Vaglio et al. 2011 [26]	RCT	18	TMX 0.5 mg/kg	None	ND	ND	ND	9/18
Van der Bilt et al. 2016 [27]	Retro	50	Prednisone	60 mg/kg	ND	42/50	31/44 C+M+U	21/31
Van der Bilt et al. 2016 [27]	Retro	68	TMX 0.49 mg/kg	None	ND	43/68	28/48 C+M+U	6/28
Brandt et al. 2013 [28]	Retro	12	Prednisone	1 mg/kg	11/18 stents	10/12	ND	2/12
Brandt et al. 2013 [28]	Retro	12	TMX 40 mg	None	10/16 stents	12/12	ND	0/12

*Stents – number of patients with removed stents or number of removed stents.

**Treatment success – definition of an author.

A – acute phase reactant normalization, C – clinical improvement, GCs – glucocorticosteroids, M – mass regression, ND – no data, Pros – prospective, RCT – randomized controlled trial, Retro – retrospective, TMX – tamoxifen, S – stable mass, U – resolution of ureteral obstruction.

Results

A review of the literature on the pharmacological treatment of IRF is presented below.

Glucocorticosteroids

Fry et al. [10] examined the effect of the mean starting dose of 30 mg of prednisolone in 24 IRF patients, 96% of whom had significant renal impairment at baseline. A maintenance dose of GCs was administered for 2–3 years. Successful therapy enabled stent removal in 18 out of 20 patients. Relapse was diagnosed in 25% of study participants after a mean follow-up of 52 months, defined as worsening of kidney function, ESR, or a periaortic mass enlargement detected in a CT scan. It is worth noting that 1 patient, who was not included in the study at the end, had a histopathological diagnosis of IRF and improved after treatment; however, his imaging findings were concerning, and he eventually developed lymphoma. It is crucial to closely observe RPF patients and if there is even a slight suspicion of malignancy,

it should be examined and excluded [10]. Van Bommel et al. [11] described treatment of 24 patients with an initial dose of 60 mg of prednisone daily, gradually reduced and maintained in a small dose for 12 months. 75% of study participants showed clinical improvement, mass regression on imaging, ureteral obstruction resolution and normalization of acute phase reactants, and as a result were considered a treatment success. Up to 72% of responders required reintroduction of pharmacotherapy due to a recurrence of disease symptoms, on average 10 months after the discontinuation of GCs. Morin et al. [12] treated 23 IRF patients with an initial dose of 1 mg/kg/day of prednisone and evaluated the efficacy of GCs alongside the correlation between persistent fluorodeoxyglucose (FDG) uptake in positron emission tomography (PET) and the risk of relapse. Up to 91% of study participants were in remission during follow-up, described as a decrease in APR and creatinine levels, resolution of disease symptoms and reduction or stabilization of retroperitoneal tissue on imaging, even though almost 70% had a high FDG uptake in PET. Altogether,

Table II. Studies evaluating non-biologic immunosuppressive agents for idiopathic retroperitoneal fibrosis

Authors	Type of study	n	Drug other than GCs	Initial dose of GCs	Stents*	Mass regression	Treatment success**	Relapse
Scheel et al. 2007 [14]	Pros	7	MMF 2 g	Prednisone 40 mg	10/11 stents	6/7	ND	0/7
Adler et al. 2008 [15]	Retro	9	MMF 2 g	1 mg/kg	5/7 patients	9/9	9/9	0/9
Scheel et al. 2011 [16]	Pros	28	MMF 2 g	Prednisone 40 mg	25/29 stents	25/28	ND	2/28
Obrenčević et al. 2019 [17]	Retro	13	MMF 2 g	Prednisone 0.5 mg/kg Methylprednisolone	6/7 patients	13/13	13/13 A+M	3/13
Marcolongo et al. 2004 [18]	Retro	15	AZA 2.5 mg/kg	Prednisone 1–1.5 mg/kg	ND	ND	15/15 C+A+U	4/15
Marcolongo et al. 2004 [18]	Retro	11	CYC 2 mg/kg or i.v. pulses	Prednisone 1–1.5 mg/kg	ND	ND	10/11 C+A+U	3/10
Prucha et al. 2016 [19]	Retro	26	AZA 100 mg	Prednisone 0.75–1 mg/kg	32/36 stents	26/26	C+M+U	2/26
Alberici et al. 2013 [20]	CT	16	MTX 15 mg/week	Prednisone 0.5–1 mg/kg	1/3 patients	Slight reduction	11/14 C+A+M	4/11
Vianello et al. 2023 [21]	Retro	15	MTX 12.5 mg/week	Prednisone 0.8–1 mg/kg	6/6 patients	14/15	14/15 C+A+M	2/14
Gao et al. 2023 [29]	CT	8	SRL 2 mg initially	Prednisone 0.8 mg/kg	ND	Nearly by half	ND	ND

*Stents – number of patients with removed stents or number of removed stents.

**Treatment success – definition as reported by original authors.

A – acute phase reactant normalization, AZA – azathioprine, C – clinical improvement, CYC – cyclophosphamide, CT – clinical trial, GCs – glucocorticosteroids, M – mass regression, MMF – mycophenolate mofetil, MTX – methotrexate, ND – no data, Pros – prospective, Retro – retrospective, SRL – sirolimus, U – resolution of ureteral obstruction.

Table III. Studies evaluating biologic agents for idiopathic retroperitoneal fibrosis

Authors	Type of study	n	Biological drug	Initial dose of GCs	Stents*	Mass regression	Treatment success**	Relapse
Oztas et al. 2023 [30]	Retro	13	RTX 1 g i.v. (1–6)	Prednisone 10 mg	2/8 patients	Significant	ND	ND
Boyeva et al. 2020 [31]	Retro	10	RTX 1 g i.v. (2)	3 patients – dose unknown	None	Significant	ND	ND
Wang et al. 2023 [32]	Clinical trial	12	TCZ 8 mg/kg every 4 weeks	None	2/4 patients	12/12	10/11 C+A+M	ND

*Stents – number of patients with removed stents or number of removed stents.

**Treatment success – definition as reported by original authors.

A – acute phase reactant normalization, C – clinical improvement, GCs – glucocorticosteroids, M – mass regression, ND – no data, Retro – retrospective, RTX – rituximab, TCZ – tocilizumab.

26% of patients had a relapse classified as recurrence of symptoms, hydronephrosis, or mass enlargement, and all of them were still receiving a maintenance dose of GC. It was reported that high FDG uptake in PET 10 months after treatment introduction was associated with an increased risk of relapse. Azizi et al. [13] achieved remission

defined as clinical improvement, decrease in CRP, ESR, and creatinine levels and reduction/stable mass on imaging in 75% of RPF patients using the primary dose of 0.5–1 mg/kg per day of GCs. All of them had hydronephrosis and had been previously treated with ureteral stents or nephrostomy. None of the study participants had a relapse.

Tamoxifen

Van Bommel et al. [24] estimated the efficacy of treatment with twice daily 20 mg TMX for 2 years in 55 patients, both women and men. Therapy was considered effective in 65% of study participants, causing alleviation of symptoms, soft tissue reduction, and resolution of ureteral obstruction. Side effects were usually mild, including hot flashes, fatigue, and loss of libido. Two patients had mood disturbances requiring dose reduction and another 2 had pulmonary embolism. Brandt et al. [25] also examined the efficiency of 40 mg of TMX per day in 31 patients with IRF and reported similar results. After a mean treatment duration of 13.3 months, fibrous mass reduction was reported in 71% of patients, and ureteral stents were removed in 58.6% of patients. Tamoxifen was discontinued in 2 participants due to thromboembolic events and in 1 patient because of painful ovarian cysts.

Studies comparing glucocorticosteroids and tamoxifen

Three studies comparing treatment of IRF with GCs to TMX were found. In the only randomized controlled study survey assessing medical therapy of idiopathic RPF, Vaglio et al. [26] estimated the risk of relapse after treatment with prednisone or TMX. After achieving clinical and laboratory remission with daily prednisone (1 mg/kg) administered for 1 month, 36 patients with IRF were divided into 2 groups. Eighteen of them continued taking prednisone 0.5 mg/kg daily, which was gradually tapered and discontinued after 8 months of treatment. The other half were treated with 0.5 mg/kg of TMX daily for 8 months. After 26-month follow-up, relapse was characterized as presence of disease symptoms in association with an increase in APR, hydronephrosis, or periaortic mass enlargement in CT/MRI. It occurred in 17% of prednisone-treated patients and 50% of patients treated with TMX. Van der Bilt et al. [27] reported that prednisone is more effective in achieving remission; however, the recurrence rate was lower in patients treated with TMX in this study. Fifty patients started their therapy at a median starting dose of 60 mg of prednisone daily, which was tapered slowly until drug withdrawal after 14 months. Sixty-eight patients in the second group were treated with 40 mg/day of TMX monotherapy for 24 months. The results revealed a quicker reduction of disease symptoms and mass regression at the first follow-up CT scan as well as a greater decrease in CRP, ESR, and creatinine serum levels in the prednisone group. The overall treatment outcome was more favorable in patients receiving prednisone monotherapy (70.5%) than in patients treated with TMX (58.3%), although the difference was

not statistically significant. Interestingly, recurrence rate, defined as recurrence of disease symptoms or periaortic tissue enlargement, was lower in the TMX group (21.4% vs. 67.7%). Brandt et al. [28] treated 1 group of 12 patients with IRF with prednisone (initial dose 1 mg/kg every other day) for 1 year and the other group of 12 patients with TMX 20 mg twice a day for the same period. There was no significant difference in mass regression or in the amount of removed stents after treatment in the 2 groups.

Mycophenolate mofetil

Scheel et al. [14] proved the therapeutic value of MMF in a prospective study. Seven patients with IRF were treated with a combined regimen of 40 mg of prednisone daily, tapered and discontinued after 6 months, and 1,000 mg of MMF twice daily. This management allowed the removal of 10 out of 11 stents and decreased the periaortic fibrous mass in 6 patients [14]. In a study by Adler et al. [15], 9 patients received 1,000 mg of MMF twice a day and prednisone at the initial dose of 1 mg/kg/day. All of the participants had periaortic infiltrate reduction and 5 out of 7 had their ureteric stents removed. None of the patients had a relapse. Promising results were also obtained by Scheel et al. [16] in a prospective study on 28 patients with RPF treated with 40 mg/day of prednisone and 1,000 mg of MMF twice daily. Mass regression was observed in 89% of the study participants, and 25 out of 29 stents were removed. Only 7% of patients had a recurrence of the disease. It was the only study which reviewed the side effects of this combined therapy. Two patients developed shingles, and 1 experienced worsened diabetes control.

Obrenčević et al. [17] treated 13 patients with MMF at an initial dose of 1,000 mg twice a day for 6 months. Eight out of all participants were additionally treated with a starting dose of 0.5 mg/kg/day of prednisone, and the rest of the patients received 250 mg of methylprednisolone for 3 days followed by 0.5 mg/kg of oral prednisone apart from MMF. Fibrous mass reduction was observed in all of the participants, while stents were removed in 6 out of 7 patients. Relapse was defined as enlargement of periaortic mass and increase of acute phase reactant levels. The authors reported a 23% recurrence rate, which was significantly higher compared to the other studies investigating therapy with MMF. However, it might be attributable to a long median follow-up of 99.4 months.

Azathioprine and cyclophosphamide

Marcolongo et al. [18] reported results supporting the effectiveness of AZA and CYC in treating IRF patients with ureteral obstruction. All patients received 1–1.5 mg/kg/day

of prednisone for 3 weeks, then the dose was gradually reduced to a complete withdrawal after 6 months. Fifteen participants were also prescribed AZA 2.5 mg/kg/day for 6 months, which was then tapered to 1.5 mg/kg/day for the subsequent 6 months, and 11 patients were treated with oral or intravenous CYC for 6 months. All study participants showed resolution of ureteral obstruction and clinical improvement, except 1 patient treated with CYC, who died of pneumonia. Seven of all the patients relapsed and required other therapy. Prucha et al. [19] presented an analysis of the treatment of 26 IRF patients with prednisone (starting dose of 0.75–1 mg/kg/day) and 100 mg of AZA daily for 6 months. All of the study participants had retroperitoneal mass reduction and the treatment allowed the removal of 89% of stents. Two patients experienced a relapse.

Methotrexate

Two studies on treating IRF with MTX were found, and in both cases the drug was used in relapsing patients. Remission was defined as clinical improvement, decrease of APR levels, and periaortic mass reduction. Importantly, both of the authors administered low doses of MTX. Alberici et al. [20] started the treatment with prednisone 0.5–1 mg/kg daily, reduced to the maintenance dose of 2.5–5 mg/day by 6 months along with MTX 15–20 mg per week in 16 relapsing patients. In 79% of study participants, the treatment was successful; 36% of these patients relapsed after MTX discontinuation. The rest of the patients continued the treatment and remained in remission. Due to sepsis and liver toxicity in 1 patient, the medications were withdrawn. Vianello et al. [21] reported high effectiveness of treatment with MTX in 15 relapsing or GC-refractory patients with IRF. The patients were prescribed MTX in a median dose of 12.5 mg per week for a median time of 20 months. Ninety-three percent of patients responded to MTX. One patient relapsed during treatment and was later diagnosed with lung cancer. Another 1 had a recurrence of disease 58 months after MTX discontinuation. During MTX treatment, some of the study participants were also taking low doses of GCs. It is worth noting that all of the patients in the studies describing MTX efficacy mentioned above had normal kidney function, which is not common in RPF patients. Methotrexate is contraindicated in renal insufficiency, and as a result it can only be used in a specific patient group. Notably, in the articles mentioned above, patients were treated with low doses of MTX as compared to doses of MTX administered in other autoimmune diseases.

Sirolimus

Sirolimus works by inhibiting the mechanistic target of rapamycin pathway (mTOR), which is involved in cell

proliferation. Gao et al. [29] found that mTOR is activated in RPF tissues.

Eight patients with idiopathic RPF were treated with a combination therapy consisting of prednisone acetate at an initial dose of 0.8 mg/kg/day until the average time of 30.8 weeks and SRL 2 mg daily for 3 days, followed by a dose of 1 mg/day for 48 weeks.

Their fibrous masses shrank on average by almost 50%. Alleviation of symptoms, reduction of acute phase reactants levels, and improvement in kidney serum marker levels were observed during the treatment. Most of the side effects, including hyperlipidemia and hyperglycemia, among others, resolved after GC discontinuation. One patient developed shingles.

Rituximab

In a retrospective study by Oztas et al. [30], almost all of the participants were refractory to previous treatment with GCs and disease-modifying antirheumatic drugs. Intravenous infusions of 1 g of RTX were administered 1 to 6 times at 15-day intervals. In the follow-up, a relevant periaortic infiltrate regression was seen. Two out of 8 patients had ureteric stents removed. Importantly, therapy with RTX enabled prednisone discontinuation in 4 patients and dose reduction in the others. During observation, 2 patients had urinary tract infections (UTIs) that required hospitalization, but both of them had ureteric stents and UTIs in the past.

Boyeva et al. [31] presented similar results after RTX therapy. Statistically significant mass regression was noted. Two out of 10 patients had infusion-related reactions. In this study, ureteral obstruction and hydronephrosis resolution were not observed. In neither paper did the authors refer to potential disease relapses.

Tocilizumab

Wang et al. [32] confirmed the effectiveness of TCZ monotherapy in 12 patients with CP. Exclusion criteria were: secondary forms of CP, diagnosed IgG4-RD, and aneurysmal dilation. The treatment consisted of 8 mg/kg of TCZ infusions every 4 weeks for at least 3 months. In 90.9% of patients, remission was observed. The periaortic mass decreased by 70% or more in 7 study participants. In the group with initially normal serum IL-6 levels, a greater reduction of the mass was noted. The only side effect of TCZ therapy was a temporary elevation of serum liver enzymes in 2 patients.

Discussion

According to the literature, there is a broad spectrum of therapeutic alternatives in IRF, and official treatment guidelines have not yet been proposed. This review focused on the pharmacological treatment.

Although individual cases of spontaneous remission of RPF have been reported, it is considered uncommon, and treatment is usually necessary [19, 33].

Glucocorticosteroids are the cornerstone of treatment, as their effectiveness in achieving remission is reported at a rate of 70.5–91% [11–13, 27]. However, the relapse rate after GC monotherapy estimated at 17–72% remains a concern and encourages the search for other long-term therapeutic options [10–13, 26–28]. Clinical improvement occurs quickly, as symptoms typically resolve in most patients after a few weeks of GC treatment [27]. It is important to stress that there is no standardized starting dose, rate of dose reduction, or duration of treatment. In the aforementioned studies, the initial GC dose was usually 0.5–1 mg/kg/day of prednisone, and therapy lasted 6–48 months [10–13]. Tamoxifen remains a viable therapeutic option, especially in patients with contraindications to GCs. Its anti-angiogenic and anti-fibrotic effects may result in inhibition of fibroblast proliferation, although its precise mechanism of action remains unknown [34, 35]. Studies comparing the efficacy of prednisone and TMX have demonstrated the superiority of GCs in achieving remission [27]. However, results regarding the relapse rate were varied [26–28]. The most common side effects of TMX are hot flashes, fatigue, and loss of libido. Those occur in up to 51% of patients [25]. Glucocorticosteroids cause hypercholesterolemia and weight gain more frequently than TMX [26].

Both GCs and TMX may induce thromboembolic events, and GCs increase the risk of cardiovascular incidents [36–38].

Importantly, GCs may obscure the presence of a possible tumor, when the diagnosis of idiopathic RPF is ambiguous [10]. To reduce the dose and duration of prednisone therapy, adding an immunosuppressive GC-sparing drug is a meaningful solution. A wide range of options, including MTX, MMF, AZA, and CYC, allows the treatment to be adjusted to the patients' comorbidities. Methotrexate may only be used in patients with preserved kidney function. Its effectiveness of 79–95% and low relapse rate of 14–36% have been proven in relapsing and GC-resistant patients. In a few study participants, it caused liver toxicity, and 1 patient developed sepsis [20, 21]. Taking AZA enabled ureteral stents to be removed in all treated patients, and only 7.7–26.7% of study participants had a relapse. Cyclophosphamide was also effective, although it caused serious side effects including leukopenia and sepsis, and 1 patient died of pneumonia during treatment [18, 19].

In addition to the immunosuppressive effect of MMF, it also exerts antifibrotic activity [39, 40]. Therapy with MMF resulted in 100% success according to 3 studies, reduction of periaortic mass in 86–100% of cases, and

a low relapse rate of 0–23% of patients. No serious adverse effects were reported [14–17]. Recent studies have explored treatment capabilities of biological drugs in RPF. The efficacy of RTX has been proven both in idiopathic and IgG4-related RPF. Despite significant fibrotic mass regression in IRF, RTX did not resolve ureteral obstruction in many patients. Two mild reactions to infusion have been described [30, 31]. Tocilizumab and SRL are treatment alternatives worth considering, especially because their effectiveness has been proven. However, more studies are needed to properly assess their clinical relevance [29, 32].

At every stage of treatment, urological procedures should be considered. Ureteral stents and nephrostomy are preferable and have similar complication rates, while ureterolysis is a more invasive, final form of therapy, to be used when other methods have failed [41, 42].

There remain uncertainties regarding the selection of immunosuppressive therapy in patients with RPF complicated by uropathy. These patients often require more intensive treatment, yet they are at increased risk of recurrent UTIs. Cyclophosphamide and biological agents such as RTX may be effective, but their use is associated with a higher risk of all infectious complications. Among 27 patients with RPF, most of whom had IgG4-related RPF, treated with RTX by Wallwork et al. [43], 3 experienced serious infections, including UTIs, pneumonia, and herpes zoster. In a study by Marcolongo et al. [18], 1 patient treated with CYC died from pneumonia.

The definition of successful treatment in RPF remains an unresolved issue. It is paramount that the most important goal is to preserve kidney function. Therefore, resolution of ureteral obstruction and fibrous tissue shrinkage are considered important therapy success indicators [11, 17, 19, 20, 24, 27]. In some studies, the presence of only 1 of those factors was described as effective disease management [16, 18, 21, 32]. C-reactive protein and ESR normalization were considered a part of achieving remission in some studies. Acute phase reactant serum levels before treatment are suboptimal predictors of response to therapy in patients treated with GCs. High levels of CRP and ESR correlate with more severe clinical symptoms [44, 45].

Fluorodeoxyglucose positron emission tomography is a promising tool in predicting treatment response in RPF patients and disease monitoring. Patients with initially negative FDG uptake are less likely to respond to therapy compared to patients with positive FDG-PET [46–48]. It is worth noting that in most individuals who achieved remission, periaortic tissue remains present. However, it is not usually metabolically active and does not indicate the possibility of recurrence [49]. Impor-

tantly, detection of antinuclear antibodies, female sex, higher prednisone dosage in the first year of treatment, and initial monotherapy with GCs or therapy with GCs and TMX compared with other drugs are associated with lower relapse rates [50].

Conclusions

There are multiple difficulties in determining the appropriate treatment regimen of IRF. First of all, due to the rarity of the disease, studies are conducted on small groups of patients, and the majority of them are retrospective. Numerous medications have been demonstrated to be effective, but so far no standardized clinical practice guidelines have been developed. Another important issue is the high relapse rate, necessitating long-term follow-up for most patients. Creating treatment recommendations requires more studies with larger patient groups and more randomized controlled trials.

Disclosures

Conflict of interest: The authors declare no conflict of interest.

Funding: No external funding.

Ethics approval: Not applicable.

Data availability: Not applicable.

References

- Vaglio A, Maritati F. Idiopathic retroperitoneal fibrosis. *J Am Soc Nephrol* 2016; 27: 1880–1889, DOI: 10.1681/ASN.2015101110.
- Fenaroli P, Maritati F, Vaglio A. Into clinical practice: diagnosis and therapy of retroperitoneal fibrosis. *Curr Rheumatol Rep* 2021; 23: 18, DOI: 10.1007/s11926-020-00966-9.
- Kermani TA, Crowson CS, Achenbach SJ, Luthra HS. Idiopathic retroperitoneal fibrosis: a retrospective review of clinical presentation, treatment, and outcomes. *Mayo Clin Proc* 2011; 86: 297–303, DOI: 10.4065/mcp.2010.0663.
- Corradi D, Maestri R, Palmisano A, et al. Idiopathic retroperitoneal fibrosis: clinicopathologic features and differential diagnosis. *Kidney Int* 2007; 72: 742–753, DOI: 10.1038/sj.ki.5002427.
- Tanaka T, Masumori N. Current approach to diagnosis and management of retroperitoneal fibrosis. *Int J Urol* 2020; 27: 387–394, DOI: 10.1111/iju.14218.
- Razok A, Romero Noboa ME, Sami F, et al. IgG4-related disease and isolated retroperitoneal fibrosis: a narrative review. *ARP Rheumatol* 2023; 2: 155–159.
- Choi YK, Yang JH, Ahn SY, et al. Retroperitoneal fibrosis in the era of immunoglobulin G4-related disease. *Kidney Res Clin Pract* 2019; 38: 42–48, DOI: 10.23876/j.krcp.18.0052.
- Wang K, Wang Z, Zeng Q, et al. Clinical characteristics of IgG4-related retroperitoneal fibrosis versus idiopathic retroperitoneal fibrosis. *PLoS One* 2021; 16: e0245601, DOI: 10.1371/journal.pone.0245601.
- Bakir B, Yilmaz F, Turkay R, et al. Role of diffusion-weighted MR imaging in the differentiation of benign retroperitoneal fibrosis from malignant neoplasm: preliminary study. *Radiology* 2014; 272: 438–445, DOI: 10.1148/radiol.14131565.
- Fry AC, Singh S, Gunda SS, et al. Successful use of steroids and ureteric stents in 24 patients with idiopathic retroperitoneal fibrosis: a retrospective study. *Nephron Clin Pract* 2008; 108: c213–20, DOI: 10.1159/000119715.
- Van Bommel EFH, Siemes C, Hak LE, et al. Long-term renal and patient outcome in idiopathic retroperitoneal fibrosis treated with prednisone. *Am J Kidney Dis* 2007; 49: 615–625, DOI: 10.1053/j.ajkd.2007.02.268.
- Morin G, Mageau A, Benali K, et al. Persistent FDG/PET CT uptake in idiopathic retroperitoneal fibrosis helps identifying patients at a higher risk for relapse. *Eur J Intern Med* 2019; 62: 67–71, DOI: 10.1016/j.ejim.2019.01.019.
- Azizi M, Zajjari Y, Rafik H, El Kabbaj D. Retroperitoneal fibrosis in the military hospital of Morocco. *Saudi J Kidney Dis Transpl* 2020; 31: 169–175, DOI: 10.4103/1319-2442.279937.
- Scheel PJJ, Piccini J, Rahman MH, et al. Combined prednisone and mycophenolate mofetil treatment for retroperitoneal fibrosis. *J Urol* 2007; 178: 140–144, DOI: 10.1016/j.juro.2007.03.057.
- Adler S, Lodermeier S, Gaa J, Heemann U. Successful mycophenolate mofetil therapy in nine patients with idiopathic retroperitoneal fibrosis. *Rheumatology (Oxford)* 2008; 47: 1535–1538, DOI: 10.1093/rheumatology/ken291.
- Scheel PJ Jr, Feeley N, Sozio SM. Combined prednisone and mycophenolate mofetil treatment for retroperitoneal fibrosis: a case series. *Ann Intern Med* 2011; 154: 31–36, DOI: 10.7326/0003-4819-154-1-201101040-00005.
- Obrenčević K, Petrović D, Aleksić P, et al. Successful treatment of idiopathic retroperitoneal fibrosis with combined immunosuppressive therapy. *Vojnosanit Pregl* 2019; 76: 1014–1021, DOI: 10.2298/VSP170714008O.
- Marcolongo R, Tavolini IM, Laveder F, et al. Immunosuppressive therapy for idiopathic retroperitoneal fibrosis: a retrospective analysis of 26 cases. *Am J Med* 2004; 116: 194–197, DOI: 10.1016/j.amjmed.2003.08.033.
- Prucha M, Kolombo I, Stadler P. Combination of steroids and azathioprine in the treatment of Ormond's disease – a single centre retrospective analysis. *Prague Med Rep* 2016; 117: 34–41, DOI: 10.14712/23362936.2016.3.
- Alberici F, Palmisano A, Urban M, et al. Methotrexate plus prednisone in patients with relapsing idiopathic retroperitoneal fibrosis. *Ann Rheum Dis* 2013; 72: 1584–1586, DOI: 10.1136/annrheumdis-2013-203267.
- Vianello F, Gargarella R, Cinetto F, et al. Usefulness of methotrexate in relapsing idiopathic retroperitoneal fibrosis. *Clin Exp Rheumatol* 2023; 41: 1544–1547, DOI: 10.55563/clinexprheumatol/atxzl5.
- Steimer A, O. Becker M. Treatment approaches for idiopathic retroperitoneal fibrosis: a systematic review with meta-analysis. *BMC Rheumatol* 2025; 9: 12. DOI: 10.1186/s41927-024-0045-z.
- Carey C, Gurumurthy G, Napier-Hemy R, Zelhof B. A review of the current treatment methods for retroperitoneal fibrosis with obstructive uropathy. *BJUI Compass* 2024; 5: 721–731, DOI: 10.1002/bco2.371.
- Van Bommel EFH, Pelkmans LG, Van Damme H, Hendriks TR. Long-term safety and efficacy of a tamoxifen-based treatment

- strategy for idiopathic retroperitoneal fibrosis. *Eur J Intern Med* 2013; 444–450, DOI: 10.1016/j.ejim.2012.11.010.
25. Brandt AS, Kamper L, Kukuk S, et al. Tamoxifen monotherapy in the treatment of retroperitoneal fibrosis. *Urol Int* 2014; 93: 320–325, DOI: 10.1159/000357814.
 26. Vaglio A, Palmisano A, Alberici F, et al. Prednisone versus tamoxifen in patients with idiopathic retroperitoneal fibrosis: an open-label randomized controlled trial. *Lancet* 2011; 378: 338–346, DOI: 10.1016/S0140-6736(11)60934-3.
 27. Van der Bilt FE, Hendriksz TR, van der Meijden WAG, et al. Outcome in patients with idiopathic retroperitoneal fibrosis treated with corticosteroid or tamoxifen monotherapy. *Clin Kidney J* 2016; 9: 184–191, DOI: 10.1093/ckj/sfv148.
 28. Brandt AS, Kamper L, Kukuk S, et al. An aid to decision-making in therapy of retroperitoneal fibrosis: dynamic enhancement analysis of gadolinium MRI. *J Clin Med Res* 2013; 5: 49–56, DOI: 10.4021/jocmr1254e.
 29. Gao H, Liu S, Mai Y, et al. Combined therapy of prednisone and mTOR inhibitor sirolimus for treating retroperitoneal fibrosis. *Ann Rheum Dis* 2023; 82: 688–697, DOI: 10.1136/ard-2022-223736.
 30. Oztas M, Altun I, Ayla AY, et al. Rituximab in the management of retroperitoneal fibrosis: a single tertiary rheumatology care center experience. *Int J Rheum Dis* 2023; 26: 1714–1721, DOI: 10.1111/1756-185X.14798.
 31. Boyeva V, Alabsi H, Seidman MA, et al. Use of rituximab in idiopathic retroperitoneal fibrosis. *BMC Rheumatol* 2020; 4: 40, DOI: 10.1186/s41927-020-00140-9.
 32. Wang A, Peng L, Zhou J, et al. Pilot study of tocilizumab monotherapy for active chronic periaortitis. *RMD Open* 2023; 9: e003007, DOI: 10.1136/rmdopen-2023-003007.
 33. Pierre S, Cordy PE, Razvi H. Retroperitoneal fibrosis: a case report of spontaneous resolution. *Clin Nephrol* 2002; 57: 314–319, DOI: 10.5414/cnp57314.
 34. Benson JR, Baum M. Tamoxifen for retroperitoneal fibrosis. *Lancet* 1993; 341: 836, DOI: 10.1016/0140-6736(93)90618-q.
 35. Garvin S, Dabrosin C. Tamoxifen inhibits secretion of vascular endothelial growth factor in breast cancer in vivo. *Cancer Res* 2003; 63: 8742–8748.
 36. Johannesdottir SA, Horvath-Puho E, Dekkers OM, et al. Use of glucocorticoids and risk of venous thromboembolism: a nationwide population-based case-control study. *JAMA Intern Med* 2013; 173: 743–752, DOI: 10.1001/jamainternmed.2013.122.
 37. Decensi A, Maisonneuve P, Rotmensz N, et al. Effect of tamoxifen on venous thromboembolic events in a breast cancer prevention trial. *Circulation* 2005; 650–656, DOI: 10.1161/01.CIR.0000154545.84124.AC.
 38. Wei L, MacDonald TM, Walker BR. Taking glucocorticoids by prescription is associated with subsequent cardiovascular disease. *Ann Intern Med* 2004; 141: 764–770, DOI: 10.7326/0003-4819-141-10-200411160-00007.
 39. Goncalves RG, Biato MA, Colosimo RDG, et al. Effects of mycophenolate mofetil and lisinopril on collagen deposition in unilateral ureteral obstruction in rats. *Am J Nephrol* 2004; 24: 527–536, DOI: 10.1159/000081706.
 40. Morath C, Schwenger V, Beimler J, et al. Antifibrotic actions of mycophenolic acid. *Clin Transplant* 2006; 20 Suppl 17: 25–29, DOI: 10.1111/j.1399-0012.2006.00597.x.
 41. Scheel PJ Jr, Feeley N. Retroperitoneal fibrosis. *Rheum Dis Clin North Am* 2013; 39: 365–381, DOI: 10.1016/j.rdc.2013.02.004.
 42. Mertens S, Zeegers AG, Wertheimer PA, et al. Efficacy and complications of urinary drainage procedures in idiopathic retroperitoneal fibrosis complicated by extrinsic ureteral obstruction. *Int J Urol* 2014; 21: 283–288, DOI: 10.1111/iju.12234.
 43. Wallwork R, Wallace Z, Perugino C, et al. Rituximab for idiopathic and IgG4-related retroperitoneal fibrosis. *Medicine* 2018; 97: 42, DOI: 10.1097/MD.00000000000012631.
 44. Pelkmans LG, Aarnoudse AJLH, Hendriksz TR, van Bommel EFH. Value of acute-phase reactants in monitoring disease activity and treatment response in idiopathic retroperitoneal fibrosis. *Nephrol Dial Transplant* 2012; 27: 2819–2825, DOI: 10.1093/ndt/gfr779.
 45. Magrey MN, Husni ME, Kushner I, Calabrese LH. Do acute-phase reactants predict response to glucocorticoid therapy in retroperitoneal fibrosis? *Arthritis Rheum* 2009; 61: 674–679, DOI: 10.1002/art.24461.
 46. Buttini EA, Maritati F, Vaglio A. [18F]-Fluorodeoxyglucose positron emission tomography and response to therapy in idiopathic retroperitoneal fibrosis. *Eur Urol* 2018; 73: 145–146, DOI: 10.1016/j.eururo.2017.09.024.
 47. Jansen I, Hendriksz TR, Han SH, et al. (18)F-fluorodeoxyglucose positron emission tomography (FDG-PET) for monitoring disease activity and treatment response in idiopathic retroperitoneal fibrosis. *Eur J Intern Med* 2010; 21: 216–221, DOI: 10.1016/j.ejim.2010.02.008.
 48. Piccoli GB, Consiglio V, Arena V, et al. Positron emission tomography as a tool for the ‘tailored’ management of retroperitoneal fibrosis: a nephron-urological experience. *Nephrol Dial Transplant* 2010; 25: 2603–2610, DOI: 10.1093/ndt/gfq051.
 49. Vaglio A, Greco P, Filice A, et al. Post-treatment residual tissue in idiopathic retroperitoneal fibrosis: active residual disease or silent “scar”? A study using 18F-fluorodeoxyglucose positron emission tomography. *Clin Exp Rheumatol* 2005; 23: 231–234.
 50. Raffiotta F, da Silva Escoli R, Quaglini S, et al. Idiopathic retroperitoneal fibrosis: long-term risk and predictors of relapse. *Am J Kidney Dis* 2019; 74: 742–750, DOI: 10.1053/j.ajkd.2019.04.020.